

# Cardiac Involvement by Burkitt Lymphoma in a 49-Year-Old Man

Kainat Khalid, MD  
Nadeen Faza, MD  
Nasser M. Lakkis, MD  
Rashed Tabbaa, MD

*Malignant metastases are among the most common cardiac masses. We report a rare case of cardiac involvement by Burkitt lymphoma in a 49-year-old man who presented with a 2-month history of dyspnea and palpitations. A transthoracic echocardiogram revealed 2 intracardiac masses in the right atrium (one of which partially encased the tricuspid valve), myocardial infiltration, and pericardial disease. Results of pleural fluid cytology and flow cytometry confirmed involvement by Burkitt lymphoma. Subsequent chemotherapy markedly reduced the intracardiac tumor burden and resolved the patient's presenting symptoms. Our case highlights the importance of cardiac imaging in diagnosing systemic illness, initiating early and appropriate treatment, and monitoring disease progression in patients with intracardiac Burkitt lymphoma. (Tex Heart Inst J 2020;47(3):210-2)*

**M**alignant metastases are among the most common cardiac masses. Approximately 9% of metastases to the heart are secondary to malignant lymphomas.<sup>1,2</sup> Burkitt lymphoma, although exceedingly rare, can present as an intracardiac mass, most often in the right atrium.<sup>3</sup> We report a case of cardiac involvement by Burkitt lymphoma in a 49-year-old man who presented with dyspnea and palpitations. Subsequent diagnostic imaging, pleural fluid cytology, and flow cytometry guided diagnosis and treatment.

## Case Report

In December 2016, a 49-year-old man presented with a 2-month history of dyspnea and palpitations. His relevant medical history included well-controlled human immunodeficiency virus (HIV) infection and Burkitt lymphoma in remission for 3 years after chemotherapy.

At presentation, the patient was experiencing atrial fibrillation with variable ventricular response (40–140 beats/min). Physical examination revealed jugular venous distention, decreased breath sounds in both lung bases, and an extra heart sound at the left lower sternal border consistent with a tumor plop. No lymphadenopathy or abdominal masses were noted. Transthoracic echocardiograms revealed 2 globular masses in the right atrium, one of which partially encased the tricuspid valve, and a thickened myocardium (Fig. 1). A computed tomogram of the chest revealed pleural effusion and a mediastinal lymphadenopathy compressing the right pulmonary artery and superior vena cava. A 1.9 × 1.6-cm filling defect was seen in the posterior right atrium (Fig. 2), which raised suspicions of lymphomatous invasion of the myocardium and pericardium. The images suggested that the dyspnea and conduction abnormalities were due to the progression of Burkitt lymphoma and invasion of the right atrium, myocardium, and pericardium. Results of pleural fluid cytology showed atypical lymphoid cells with enlarged nuclei and prominent nucleoli. Results of flow cytometry confirmed a CD10-positive B-cell population, consistent with Burkitt lymphoma.

The patient was started on an intravenous chemotherapy regimen consisting of rituximab (375 mg/m<sup>2</sup> on day 1), cyclophosphamide (800 mg/m<sup>2</sup> on day 1 and 200 mg/m<sup>2</sup> on days 2–5), vincristine (1.5 mg/m<sup>2</sup> on days 1 and 8), doxorubicin (40 mg/m<sup>2</sup> on day 1), and methotrexate (a 300 mg/m<sup>2</sup> loading dose on day 10 followed by a 2,700 mg/m<sup>2</sup> infusion over 24 hours). After one cycle of chemotherapy, an echocardiogram showed a marked reduction in the tumor burden (Fig. 3), and the patient's presenting symptoms had resolved. He continued receiving chemotherapy thereafter, but his cancer status after the first cycle of chemotherapy was unknown to us.

**Key words:** Burkitt lymphoma/complications; echocardiography; heart neoplasms/diagnostic imaging; tomography, x-ray computed

**From:** Section of Cardiology, Department of Internal Medicine, Baylor College of Medicine, One Baylor Plaza, Houston, Texas 77030

**Address for reprints:**  
Kainat Khalid, MD,  
Baylor College of Medicine,  
One Baylor Plaza,  
Houston, TX 77030

**E-mail:**  
kkhalid26@gmail.com

© 2020 by the Texas Heart®  
Institute, Houston

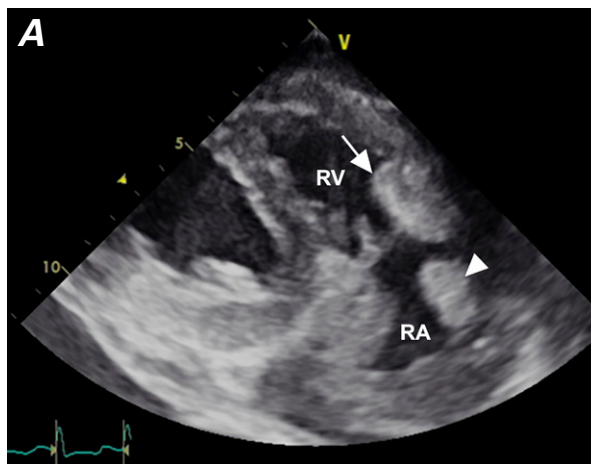

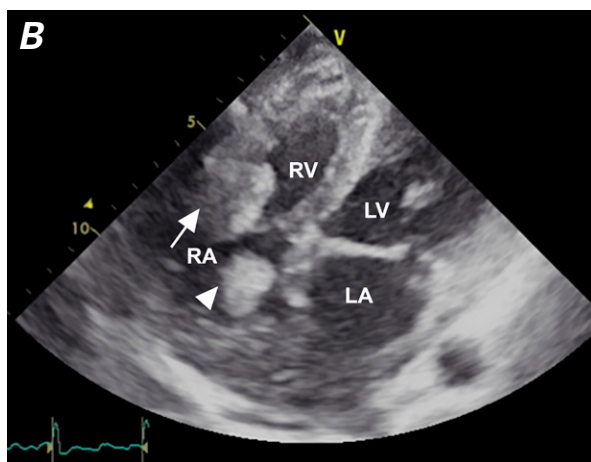

**Fig. 1** Transthoracic echocardiograms. **A)** The right ventricular inflow view shows a globular mass in the right atrium (arrow-head) and another partially encasing the tricuspid valve (arrow). **B)** The apical 4-chamber view shows the same masses and a thickened myocardium.

LA = left atrium; LV = left ventricle; RA = right atrium; RV = right ventricle



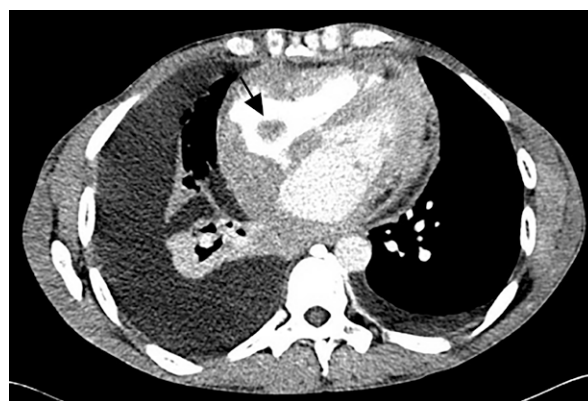

**Fig. 2** Computed tomogram of the chest shows an enlarged heart with diffusely thickened myocardium, pleural effusion, and a 1.9 × 1.6-cm filling defect in the posterior right atrium (arrow).



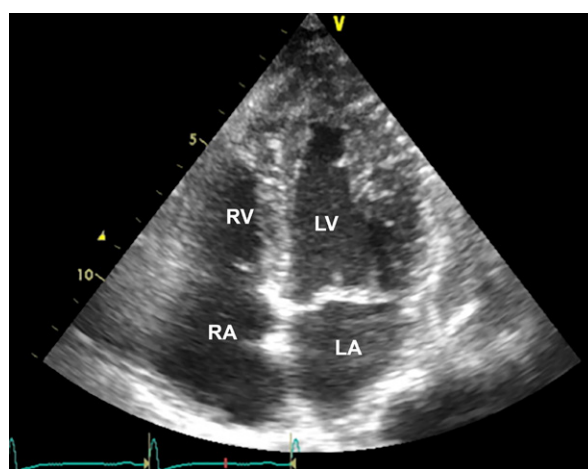

**Fig. 3** Transthoracic echocardiogram (apical 4-chamber view) after one cycle of chemotherapy shows marked reduction in the intracardiac tumor burden.

LA = left atrium; LV = left ventricle; RA = right atrium; RV = right ventricle

## Discussion

Nonmalignant intracardiac masses are typically infections, thrombi, structural abnormalities, and benign neoplasms such as myxomas, lipomas, and angiomas.<sup>3</sup> On the other hand, malignant intracardiac masses are typically breast, lung, or melanoma metastases; primary cardiac tumors are less common.<sup>3</sup> Lymphoma metastases to the heart have an estimated incidence of 9% to 24%.<sup>1,3</sup> They often occur in immunocompromised patients (for example, HIV-positive patients), but are still unusual.<sup>3</sup> Most lymphoma metastases are diffuse large B-cell lymphomas.<sup>1,3</sup>

To our knowledge, only 22 cases of intracardiac Burkitt lymphoma have been reported.<sup>3</sup> Most occurred in men.<sup>1,3</sup> As in our case, the presenting symptoms were usually shortness of breath and palpitations or extra

heart sounds; however, these symptoms are nonspecific and difficult to associate with cardiac metastases.<sup>1,3</sup> The tumor typically involved the right atrium (16 cases, 71%) or the left atrium (5 cases, 23%).<sup>3</sup> Only 2 case reports noted more extensive involvement: in the intra-atrial septum and pulmonary infundibulum in one case, and in the right and left atria, right ventricle, and tricuspid valve in the other.<sup>3</sup> Our patient's case is unique because the metastatic lymphoma caused substantial myocardial infiltration and pericardial disease. Such extensive involvement by a rare intracardiac tumor has not been reported.

Our case highlights the importance of cardiac imaging in diagnosing systemic diseases and in monitoring the response to treatment. Echocardiography was performed early because of the patient's arrhythmia and associated dyspnea. The echocardiographic evidence

of extensive cardiac tumor and the patient's history of Burkitt lymphoma prompted us to obtain a CT scan of the chest and analyze pleural fluid. A follow-up echocardiogram obtained after one cycle of chemotherapy showed a substantial reduction in intracardiac tumor burden.

## References

---

1. McDonnell PJ, Mann RB, Bulkley BH. Involvement of the heart by malignant lymphoma: a clinicopathologic study. *Cancer* 1982;49(5):944-51.
2. Nomoto N, Tani T, Konda T, Kim K, Kitai T, Ota M, et al. Primary and metastatic cardiac tumors: echocardiographic diagnosis, treatment and prognosis in a 15-years single center study. *J Cardiothorac Surg* 2017;12(1):103.
3. Chan O, Igwe M, Breburda CS, Amar S. Burkitt lymphoma presenting as an intracardiac mass: case report and review of literature. *Am J Case Rep* 2016;17:553-8.