

Effectiveness of Bidirectional Glenn Shunt Placement for Palliation

in Complex Congenitally
Corrected Transposed Great Arteries

Kai Ma, MD, PhD
Lei Qi, MD, PhD
Zhongdong Hua, MD
Keming Yang, MD
Hao Zhang, MD, PhD
Shoujun Li, MD
Sen Zhang, MD, PhD
Fengpu He, MD, PhD
Guanxi Wang, MD

Presented at the American
College of Cardiology 65th
Annual Scientific Session and
Expo, Chicago, 2–4 April
2016.

Key words: Abnormalities,
multiple/surgery; arterio-
venous shunt, surgical/
methods; cardiac surgi-
cal procedures/methods;
disease-free survival; Fontan
procedure/adverse effects;
reoperation; retrospective
studies; transposition of
great vessels/complications/
physiopathology/surgery;
treatment outcome; ventricu-
lar function

From: Pediatric Cardiac
Surgery Center, State Key
Laboratory of Cardiovascular
Disease, National Center
for Cardiovascular Disease,
Fuwai Hospital, Chinese
Academy of Medical Sciences
and Peking Union Medical
College, Beijing 100037,
People's Republic of China

Address for reprints:
Shoujun Li, MD, Department
of Cardiac Surgery, Fuwai
Hospital, Chinese Academy
of Medical Sciences and
Peking Union Medical College,
167 Beilishi Rd., Xicheng
District, Beijing 100037, PRC

E-mail:
drlishoujunsj@yahoo.com

© 2020 by the Texas Heart®
Institute, Houston

Surgery for complex congenitally corrected transposed great arteries is one of the greatest challenges in cardiovascular surgery. We report our experience with bidirectional Glenn shunt placement as a palliative procedure for complex congenitally corrected transposition.

We retrospectively identified 50 consecutive patients who had been diagnosed with congenitally corrected transposition accompanied by left ventricular outflow tract obstruction and ventricular septal defect and who had then undergone palliative bidirectional Glenn shunt placement at our institution from January 2005 through December 2014. Patients were divided into 3 groups according to subsequent surgeries: Fontan completion (total cavopulmonary connection, 13 patients) (group 1), anatomic repair (hemi-Mustard and Rastelli procedures without Glenn takedown, 11 patients) (group 2), and prolonged palliation (no further surgery, 26 patients) (group 3).

After shunt placement, no patient died or had ventricular dysfunction. Overall, mean oxygen saturation increased significantly from 79.5% ± 13.5% preoperatively to 94.1% ± 7.3% (P < 0.001). The median time from shunt placement to Fontan completion and anatomic repair, respectively, was 2.1 years (range, 1.6–5.2 yr) and 1.1 years (range, 0.6–2.4 yr). Only 2 late deaths occurred, both in group 1. In group 3, time from shunt placement to latest follow-up was 4.5 years (range, 2.3–8 yr). At latest follow-up, mean oxygen saturation was 91.6% ± 10.3%, and no patients had impaired ventricular function.

Bidirectional Glenn shunt placement as an optional palliative procedure for complex congenitally corrected transposition has favorable outcomes. Later, patients can feasibly be treated by Fontan completion or anatomic repair. Use of a bidirectional Glenn shunt for open-ended palliation is also acceptable. (Tex Heart Inst J 2020;47(1):15-22)

Congenitally corrected transposition of the great arteries (CCTGA) is characterized by a combination of atrioventricular and ventriculoarterial discordance. A morphologic left ventricle (LV) and a morphologic right ventricle (RV), respectively, support the pulmonary and systemic circulations.¹ Moreover, cardiac malposition, LV outflow tract obstruction (LVOTO), anomalous pulmonary venous connection, remote ventricular septal defect (VSD), unbalanced ventricles, and heterotaxy syndrome sometimes present concurrently with CCTGA, substantially increasing the surgical difficulty.²

Surgical options range from univentricular palliation to highly complex procedures such as the double-switch operation or 1½ ventricular repair.³ Deciding on the optimal surgical strategy for complex CCTGA (when accompanied by VSD and LVOTO) has generated much interest and controversy over the past few decades.

Bidirectional Glenn shunt placement (BDG), an established palliative procedure for univentricular heart, is one option for treating complex CCTGA.⁴ In addition to its use toward Fontan completion, BDG may also be considered as a bridge to 1½ ventricular repair.⁵ However, its palliative role in the treatment of potentially septatable CCTGA-affected hearts has not been extensively investigated. Therefore, we retrospectively reviewed the long-term outcomes of all patients at our institution who were diagnosed with complex CCTGA accompanied by LVOTO and VSD and underwent BDG (with or without subsequent surgery), in order to investigate its effectiveness for palliation and to evaluate further the outcomes in patients who underwent subsequent surgeries.

Patients and Methods

We retrospectively identified 50 consecutive patients who had been diagnosed with CCTGA accompanied by LVOTO and VSD and had then undergone palliative BDG at our institution from January 2005 through December 2014. The patients were divided into 3 groups according to subsequent surgery (Fig. 1): Fontan completion (total cavopulmonary connection [TCPC], 13 patients) (group 1); anatomic repair (hemi-Mustard and Rastelli procedures without Glenn takedown, 11 patients) (group 2); and prolonged palliation (no further surgery, 26 patients) (group 3). Patients who underwent hemi-Mustard and Rastelli procedures concomitantly with BDG were excluded from this cohort. This study was approved by the Ethics Committee at Fuwai Hospital, which waived the need for patient consent for publishing follow-up data on these patients. Complete follow-up information was obtained for all patients.

Indications and Timing of Bidirectional Glenn Shunt Placement

Patients underwent BDG when they presented with cyanosis or tricuspid regurgitation (TR). In groups 1 and 3, all patients had an anatomic contraindication to biventricular repair (for example, unbalanced ventricles, remote VSD, or substantial chordae straddling). In group 2, all patients had cardiac malposition; of those, 7 underwent BDG as a first step toward single ventricular repair at other institutions, but were then selected for 1½ ventricular repair at our center. Another 4 patients with severe dysfunction of other organs underwent first-stage BDG before undergoing hemi-Mustard and Rastelli procedures because cardiopulmonary bypass would have been unsafe at that time.

Surgical Choice after Bidirectional Glenn Shunt Placement

Patients were selected for subsequent surgical treatment according to anatomic or socioeconomic factors. In group 1, all patients had an anatomic contraindication

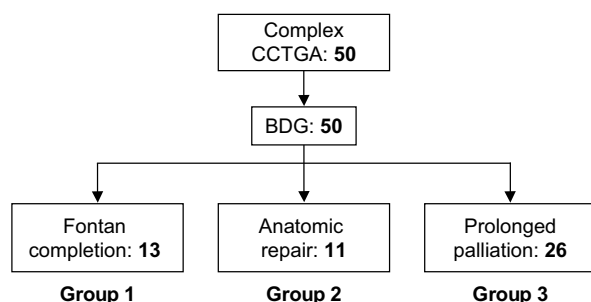

Fig. 1 Diagram shows patients divided into 3 groups according to subsequent surgery.

BDG = bidirectional Glenn shunt placement; CCTGA = congenitally corrected transposition of the great arteries

to septation and underwent TCPC as the ending stage of univentricular repair. In group 2, all patients had a potentially septatable anatomy despite the presence of positional anomalies that substantially increased the complexity of the Senning procedure. Therefore, 1½ ventricular repair with a simpler atrial approach (hemi-Mustard) was performed in group 2. In group 3, all patients had an anatomic contraindication to septation, so Fontan completions were planned. However, none underwent the second-stage TCPC, mainly for reasons that included low medical compliance and financial constraints.

Surgical Techniques

Bidirectional Glenn Shunt Placement. Before BDG, major aortopulmonary collateral arteries were occluded and ligated, and previously placed systemic-to-pulmonary shunts were removed. For the BDG anastomosis, the superior vena cava (SVC) was anastomosed to the pulmonary artery (PA) branch in an end-to-side fashion. Concomitant repair of total anomalous pulmonary venous connection (TAPVC) and pulmonary arterioplasty were performed when indicated. Cardiopulmonary bypass was instituted when these associated procedures were performed. Concomitant tricuspid repair was performed only when an associated procedure necessitated aortic cross-clamping. Pulmonary artery pressure was monitored with transducers through the main PA before Glenn anastomosis and through the SVC after Glenn anastomosis. Ligation or banding of the main PA was avoided when pulmonary stenosis or atresia was present. The main PA was banded with a polytetrafluoroethylene strip to achieve a mean PA pressure or central venous pressure <16 mmHg. If the central venous pressure was lower than 16 mmHg, the azygos vein was ligated. In patients younger than 6 months, a modified Blalock-Taussig shunt operation was performed before BDG to relieve cyanosis and promote the growth of branch PAs.

1½ Ventricular Repair. Hemi-Mustard and Rastelli procedures were performed as the second-stage surgery to achieve 1½ ventricular repair. The procedures were done with patients under cardiopulmonary bypass and moderate hypothermia. After aortic cross-clamping and administration of cold crystalloid cardioplegia solution, the hemi-Mustard procedure was performed first. The atrial septum was completely excised, the coronary sinus was unroofed, and a bovine pericardial baffle was constructed to divert blood flow from the inferior vena cava and coronary sinus (including the left SVC if needed) to the tricuspid valve and RV. For the Rastelli procedure, a Dacron intraventricular baffle connecting the LV to the aorta was fashioned through a right ventriculotomy. Right ventricular-PA continuity was then established by constructing a bovine jugular vein conduit. Temporary epicardial pacemaker leads were regularly placed.

Total Cavopulmonary Connection. Either a lateral tunnel or extracardiac conduit technique (with or without cardiopulmonary bypass, depending on the surgeon's preference) was used to create a cavopulmonary connection in patients with anatomic restrictions precluding septation (for example, unroutable VSD, severe chordae straddling, or unusual coronary artery pattern and unbalanced ventricle). The decision whether to fenestrate was made intraoperatively according to guidelines that included TCPC pressure >18 mmHg or more than mild atrioventricular valvular regurgitation. The technique used for TCPC was similar to that described by Talwar and associates.⁶

Data Collection and Definitions

Demographic and clinical data were obtained from our local institutional database. Every patient with CCTGA had undergone angiography and catheterization before surgery. Echocardiographic analysis was used to characterize systolic ventricular function and the severity of TR. A single cardiologist reviewed all previous echocardiograms and performed independent measurements. In this study, SO_2 always referred to pulse oximeter oxygen saturation. Postoperative pleural effusion lasting longer than 10 days was considered prolonged. The degree of valvular regurgitation was graded from 0 to 4 according to the Sellers classification and then expressed numerically as follows: 0, absent or trivial; 1, mild; 2, moderate; and 3, severe.⁷ Valvular regurgitation was considered significant when documented as moderate or severe, and ventricular dysfunction was defined as an ejection fraction (EF) <0.50. New York Heart Association (NYHA) functional classification was based on subjective symptoms. Thus, we documented the time at which a patient reported related symptoms as the time at which NYHA class III/IV function was achieved.

Statistical Analysis

Results are presented as mean \pm SD for continuous variables with normal distribution, as median and range for variables with nonnormal distribution, and as number and percentage for categorical variables. The Student *t* test, analysis of variance, χ^2 test, or Fisher exact test was applied in univariate analysis. The Bonferroni test was used in pairwise comparisons. Multivariate analysis could not be performed because the ratio of events per variable was too small. $P < 0.05$ was considered statistically significant. Data were analyzed with SPSS version 17.0 for Windows (SPSS, an IBM company).

Results

From January 2005 through December 2014, 123 patients with a diagnosis of CCTGA accompanied by LVOTO and VSD underwent surgery at our center. Of those, 50 patients underwent BDG as a palliative

procedure. All 50 patients had substantial LVOTO and nonrestrictive VSD; 34 patients (68%) also presented with cardiac positional anomalies. Five patients had pulmonary atresia, and the other 45 had pulmonary stenosis with a trans-LVOTO pressure gradient >70 mmHg. Table I documents the incidence of associated anomalies, preoperative TR, and previous modified Blalock-Taussig shunt operation.

The patients in group 3 were significantly older at the time of BDG than those in groups 1 and 2, which by comparison were similar in age. The mean weight at BDG was significantly higher in group 3 than in groups 1 and 2. Mesocardia was more frequent in group 2 than in groups 1 and 3. However, there was no statistically significant difference between the 3 groups in mean preoperative SO_2 , mean PA pressure, mean Nakata index, or mean systemic ventricular EF or in the incidence of TR, previous modified Blalock-Taussig shunt operation, concomitant major aortopulmonary collateral arteries, heterotaxy syndrome, or TAPVC.

Perioperative Outcomes of Bidirectional Glenn Shunt Placement

At the time of BDG, 5 patients underwent TAPVC repairs; 2, tricuspid repairs; and 4, major aortopulmonary collateral artery occlusions. No patients needed pulmonary arterioplasty. The mean cardiopulmonary bypass and aortic cross-clamp times for the patients who underwent TAPVC were 83.6 ± 28.2 and 52.9 ± 17.6 min. No patients died, and none required Glenn take-down after BDG. Three patients had prolonged pleural effusions lasting for 21, 14, and 17 days, respectively. Immediately after BDG, the mean SO_2 increased significantly, from $79.5\% \pm 13.5\%$ preoperatively to $94.1\% \pm 7.3\%$ ($P < 0.001$). Neither the mean PA pressure nor the mean systemic ventricular EF changed significantly. There was no statistically significant difference between groups in postoperative mean SO_2 , mean PA pressure, mean systemic ventricular EF, or prolonged pleural effusion. Tricuspid regurgitation improved, although not significantly (Fig. 2A).

Outcomes of Fontan Completion (Group 1)

The median time from BDG to Fontan completion in group 1 was 2.1 years (range, 1.6–5.2 yr). All 13 patients in this group underwent TCPC (10 lateral tunnel and 3 extracardiac conduit) as the Fontan procedure. Five patients (38.5%) underwent fenestration, and 4 patients (30.8%) underwent concomitant tricuspid repair.

Early after TCPC, no patients died, and none had ventricular dysfunction. The mean SO_2 increased but not significantly from $85.3\% \pm 13.4\%$ to $93.6\% \pm 15.7\%$. During the 4.3-year follow-up period (range, 1.5–6.2 yr), 2 late deaths (15.4%) occurred. One patient had refractory low cardiac output syndrome 19 months after TCPC and died one month later; the

TABLE I. Patient Characteristics and Outcomes of Bidirectional Glenn Shunt Placement

Variable	Group 1 (Fontan Completion) (n=13)	Group 2 (Anatomic Completion) (n=11)	Group 3 (Prolonged Palliation) (n=26)	Total (N=50)	P Value
Patient Characteristics					
Age at BDG (yr)	2.1 ± 1.8	1.1 ± 1.3	4.5 ± 3.7	3.7 ± 2.2	0.004*
Weight at BDG (kg)	14.6 ± 4.2	8.5 ± 3.1	20.3 ± 7.2	17.2 ± 14.9	<0.001*
Preoperative So ₂ (%)	80.7 ± 7.3	82.9 ± 10.6	75.3 ± 14.7	79.5 ± 13.5	0.181*
Preoperative mPAP (mmHg)	14.5 ± 3.5	14.8 ± 2.7	13.9 ± 3.3	14.3 ± 3.1	0.686*
Nakata index (mm ² /m ²)	243.3 ± 73.5	252.6 ± 80.3	240.8 ± 68.5	245.3 ± 72.7	0.891*
Systemic ventricular EF (%)	62.3 ± 10.6	64.7 ± 8.9	58.7 ± 11.5	61.8 ± 10.3	0.243*
Tricuspid regurgitation	—	—	—	—	0.948**
None	3 (23.1)	3 (27.3)	6 (23.1)	12 (24)	—
Mild	7 (53.8)	5 (45.5)	11 (42.3)	23 (46)	—
Moderate	2 (15.4)	1 (9.1)	3 (11.5)	6 (12)	—
Severe	1 (7.7)	2 (18.2)	6 (23.1)	9 (18)	—
Previous modified BT shunt	1 (7.7)	0	2 (7.7)	3 (6)	0.638**
MAPCA	1 (7.7)	1 (9.1)	2 (7.7)	4 (8)	0.989**
Heterotaxy syndrome	2 (15.4)	0	3 (11.5)	5 (10)	0.425**
TAPVC	2 (15.4)	0	3 (11.5)	5 (10)	0.425**
Levocardia	5 (38.5)	0	9 (34.6)	14 (28)	0.062**
Dextrocardia	5 (38.5)	1 (9.1)	10 (38.5)	16 (32)	0.183**
Mesocardia	3 (23.1)	10 (90.9)	7 (26.9)	20 (40)	<0.001**
Hematocrit (%)	52.2 ± 9.5	50.5 ± 11.3	53.8 ± 12.7	52.4 ± 10.8	0.853*
BDG Outcomes					
Postoperative So ₂ (%)	93.7 ± 5.3	93.6 ± 9.2	95.2 ± 7	94.1 ± 7.3	0.748*
Postoperative mPAP (mmHg)	12.2 ± 3.4	13.1 ± 3.7	12.6 ± 3.1	12.8 ± 3.4	0.803*
Systemic ventricular EF (%)	64.7 ± 9.8	65.1 ± 10.3	62.5 ± 13.1	64.3 ± 12.7	0.773*
Prolonged pleural effusion	1 (7.7)	0	2 (7.7)	3 (6)	0.638**

BDG = bidirectional Glenn shunt placement; BT = Blalock-Taussig; EF = ejection fraction; MAPCA = major aortopulmonary collateral arteries; mPAP = mean pulmonary artery pressure; So₂ = oxygen saturation; TAPVC = total anomalous pulmonary venous connection

* Student t test

** χ^2 test

Data are presented as mean ± SD or as number and percentage. *P* < 0.05 was considered statistically significant.

other had a brainstem embolism and died 5 months after TCPC. Among the 11 survivors, one patient experienced protein-losing enteropathy (9.1%), 2 patients were in NYHA class III/IV (18.2%), and 2 patients had substantial atrioventricular regurgitation (18.2%). However, neither tricuspid reintervention nor transplantation was necessary. Figure 2B shows dynamic changes in TR, although the changes were not significant.

Outcomes of Anatomic Repair (Group 2)

The median time from BDG to 1½ ventricular repair in group 2 was 1.1 years (range, 0.6–2.4 yr). The me-

dian follow-up time was 3.4 years (range, 1.2–4.5 yr). At the time of 1½ ventricular repair, 2 patients underwent tricuspid repairs; 2, mitral repairs; and 1, permanent pacemaker implantation. The mean So₂ increased from 83.6% ± 10.9% to 96.5% ± 4.2% (*P* = 0.006). The mean cardiopulmonary bypass and aortic cross-clamp times were 223.8 ± 34.1 and 158.2 ± 28.3 min. In one case, systemic venous obstruction was noted after the patient's discharge from the operating room, so a repeat hemi-Mustard procedure was performed. The mean mechanical ventilation time and mean intensive care unit stay were 146.3 ± 30.6 h and 8.2 ± 2.7 d. No

death, ventricular dysfunction, or pleural effusion was noted after 1½ ventricular repair. At the latest follow-up, the mean systemic ventricular EF was 0.63 ± 0.09 , and no patient was in NYHA class III/IV. The mean SO_2 was $95.5\% \pm 6.9\%$, and only one patient had an SO_2 below 95%. Figure 2C shows dynamic changes in TR, although the changes were not significant.

Outcomes of Prolonged Palliation (Group 3)

The median follow-up time in group 3 was 4.5 years (range, 2.3–8 yr). During the follow-up period, no patients died, and none had impaired ventricular function. The mean SO_2 at latest follow-up was $91.6\% \pm 10.3\%$. One patient (3.8%) was documented in NYHA class III/IV. However, pulmonary arteriovenous fistula (presenting as obvious cyanosis and a sharp decrease in SO_2) developed in 3 patients at 4.6, 6.2, and 5.2 years, respectively, after BDG. Figure 2D shows a slight, though not significant, increase in TR at follow-up.

Overall Mortality Rates and Functional Status

For the entire cohort, the estimated survival rate after last surgical procedure was 98% at 1 year, 95.7% at

3 years, and 95.6% at 5 years; the estimated proportion (expressed as a percentage) of patients in NYHA class I/II at the respective times was 100%, 96.6%, and 85.2% (Fig. 3).

Discussion

From January 2005 through December 2014, 50 patients who had a diagnosis of CCTGA accompanied by LVOTO and VSD underwent BDG as a palliative procedure at our center. Mid- to long-term outcomes were favorable in the entire cohort, including patients who subsequently underwent second-stage TCPC (group 1), second-stage hemi-Mustard and Rastelli procedures (group 2), or prolonged palliation with BDG (group 3). During the same period, 48 patients underwent a double-switch procedure at our center (those patients were not included in this study).

Other investigators have reported excellent in-hospital and midterm survival rates after the double-switch operation.^{8,9} However, patients with atrioventricular discordance usually have an associated cardiac abnormality such as a VSD and morphologic LVOTO.¹⁰ The hemo-

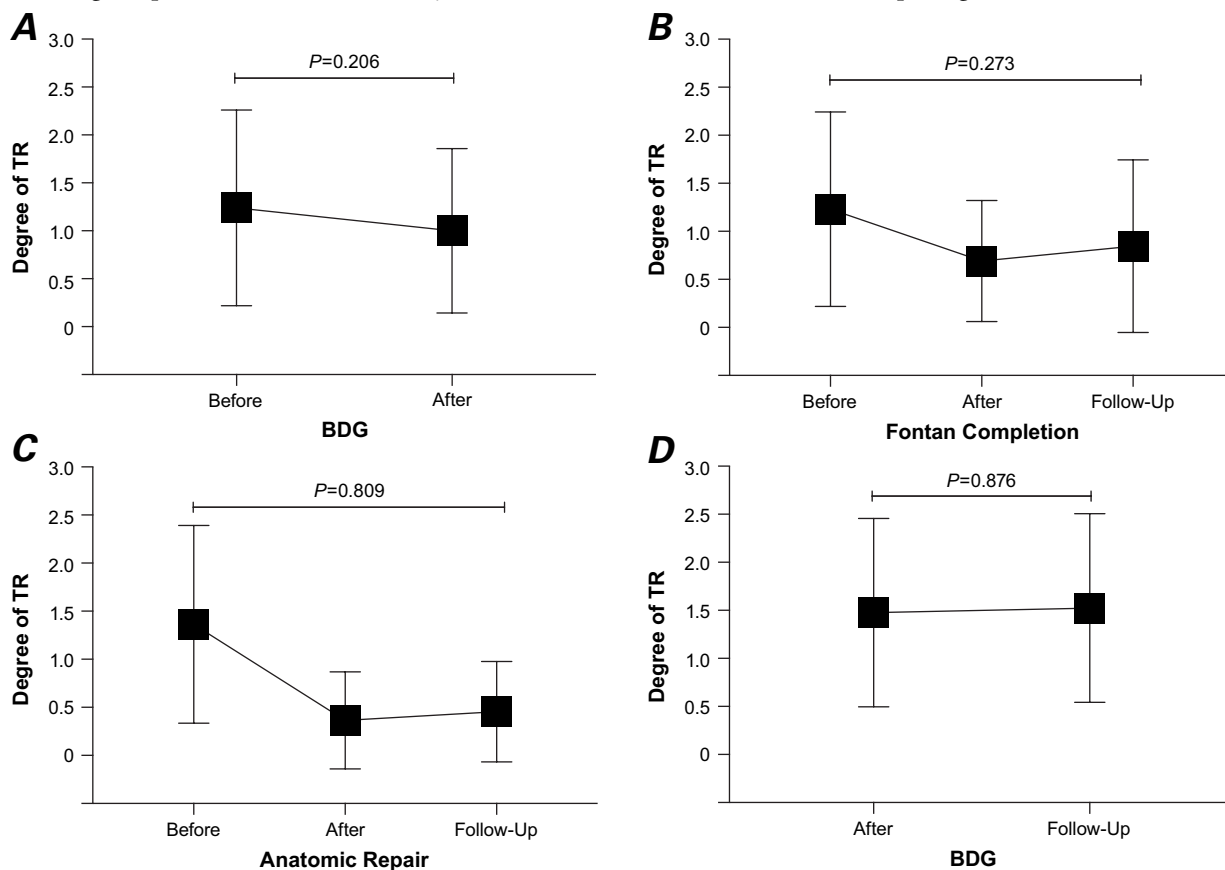

Fig. 2 Graphs show the degree of tricuspid regurgitation (TR) graded according to Sellers classification and expressed as a numerical score (0, absent or trivial; 1, mild; 2, moderate; 3, severe) **A)** before and after bidirectional Glenn shunt placement (BDG) in the entire cohort; **B)** before and after Fontan completion by total cavopulmonary connection and at follow-up in group 1; **C)** before and after anatomic repair (1½ ventricular repair) and at follow-up in group 2; and **D)** after BDG and at follow-up in group 3.

Data are presented as mean ± SD. $P < 0.05$ (Student t test) was considered statistically significant.

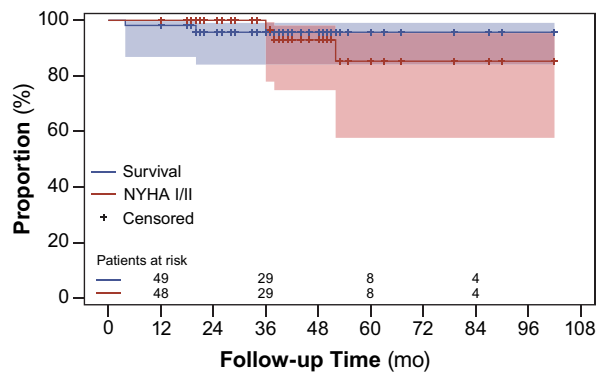

Fig. 3 Graph shows curves for estimated survival and proportion of patients in New York Heart Association (NYHA) functional class I/II, with 95% confidence intervals, after last surgical procedure.

dynamics in such complex cases are quite different from those in cases of simple CCTGA.¹¹ Malposition of the cardiac apex, which substantially increases the difficulty of surgical repair, is also often seen.^{10,12} In addition to VSD and LVOTO, most of our patients had positional anomalies; many also presented with TAPVC or heterotaxy syndrome. The optimal palliative procedure in this challenging group remains largely unknown.

Bidirectional Glenn shunt placement has become an effective palliative procedure and a standard intermediate step toward TCPC.¹³ In our center, we prefer 2-stage univentricular palliation (BDG first, then TCPC). Patients with complex CCTGA may benefit from the relatively simple technique of BDG, which should theoretically improve cardiac function, alleviate cyanosis, and lower perioperative risks. Zias and colleagues⁴ proved that BDG could satisfactorily unload the RV in a canine model of CCTGA. In the current study, the mean SO_2 improved significantly, cardiac function remained normal, and none of the patients died after BDG, all of which suggests an effective role for BDG in treating patients with complex CCTGA. In comparison, among all 373 patients who underwent BDG at our institution (not just those with CCTGA) from January 2008 to December 2013, 3 patients died (mortality rate, 0.8%).¹⁴

In patients with contraindications to ventricular septation, BDG has been applied mainly as a bridge to Fontan completion with favorable outcomes.^{15,16} Although some authors have pointed out that univentricular palliation may produce results equivalent to or better than those of anatomic repair for CCTGA,^{17,18} we noted 2 late deaths and one failed Fontan completion in our patients who underwent TCPC for that purpose (group 1). However, no patients in our cohort who underwent prolonged palliation with BDG died or had ventricular dysfunction, indicating the need for careful consideration when deciding on the second-stage TCPC. Reddy and associates¹⁹ suggested that possible

long-term complications of BDG (pulmonary arteriovenous fistula, systemic venous collateral vessels, and poor PA growth) would be neutralized by antegrade flow to the main PA. In the present study, main PA ligation was always avoided, leading to a low incidence of BDG complications (only 3 documented cases of pulmonary arteriovenous fistula).

Concern is rising about performing the double-switch operation in patients with CCTGA and positional heart anomalies. Complex anatomy, including dextrocardia and mesocardia, can greatly affect surgical views when creating the atrial baffle during the Senning procedure.²⁰ One important advantage of the hemi-Mustard procedure over conventional atrial baffle procedures, which might be complicated by positional abnormalities, is its relatively simple technique.⁵ Hence, $1\frac{1}{2}$ ventricular repair is indicated when dextrocardia or mesocardia is present. In our cohort, all 11 patients who underwent the hemi-Mustard and Rastelli procedures had associated cardiac malposition. The excellent survival rate (100%) and excellent functional status (all in NYHA class I/II) in this group were consistent with the reported advantages of $1\frac{1}{2}$ ventricular repair.⁵

In our cohort, patients who underwent prolonged palliation (group 3) were older and weighed more than the other patients at the time of BDG. In addition, none of the patients in group 3 achieved Fontan completion, mainly because of low medical compliance or financial constraints (neither factor is rare in developing countries). We hypothesize that late referral in this group contributed the most to the differences in age and weight between the groups. For patients undergoing univentricular palliation, atrioventricular valve regurgitation remains an independent risk factor for unfavorable outcomes.²¹ Atrioventricular valvuloplasty or replacement remains one of the most challenging fields in pediatric cardiac surgery.²² Moreover, tricuspid problems often present in patients with CCTGA and can lead to deteriorating ventricular function after BDG and TCPC. However, TR did not increase in any of our 3 groups either early after BDG or at latest follow-up (Fig. 2), which is evidence of BDG's usefulness as a palliative procedure for CCTGA associated with VSD and LVOTO.

Investigators have reported favorable surgical outcomes for patients with CCTGA through the application of multiple surgical strategies, including univentricular repair, double switch and modifications, and $1\frac{1}{2}$ ventricular repair.^{6,23-29} In our cohort, with its more complex cardiac anatomy, the overall survival rate (95.6% at 5 yr), functional status (85.2% in NYHA class I/II), and low incidence of reintervention are comparable, which further supports BDG as an optional palliative procedure. However, chronic cyanosis, polycythemia, and reduced exercise capacity may develop after BDG, thereby increasing the need for long-term follow-up. Therefore, we recommend palliative BDG and subsequent Fontan completion

or 1½ ventricular repair, when feasible, in patients who have CCTGA accompanied by LVOTO and VSD and who have a contraindication to biventricular repair of the cardiac positional anomaly.

Limitations of our study include its single-institutional and retrospective nature. The relatively small sample size may lead to a false-negative result when comparing variables between groups. The groups of patients were not strictly comparable because of their different anatomic factors. Lack of exercise testing data was a substantial limitation and should be investigated further. Moreover, the follow-up duration remains short, and long-term follow-up is warranted.

In conclusion, BDG can be used to palliate complex CCTGA. It produces favorable short- to midterm outcomes and can be feasibly followed by Fontan completion and anatomic repair. Use of BDG for open-ended palliation is also acceptable but necessitates careful long-term monitoring of patients who are at risk for further hemodynamic compromise.

Acknowledgments

We gratefully acknowledge our colleagues, perfusionists, nurses, and others who cared for the children whose cases we have analyzed and reported on here.

References

1. Wilkinson JL, Cochrane AD, Karl TR. Congenital Heart Surgery Nomenclature and Database Project: corrected (discordant) transposition of the great arteries (and related malformations). *Ann Thorac Surg* 2000;69(4 Suppl):S236-48.
2. Del Nido PJ, Hraska V, Mayer JE Jr. Corrected transposition of the great arteries. In: Kaiser LR, Kron IL, Spray TL, editors. *Mastery of cardiothoracic surgery*. Philadelphia: Lippincott Williams & Wilkins; 1998. p. 800-4.
3. Karl TR. The role of the Fontan operation in the treatment of congenitally corrected transposition of the great arteries. *Ann Pediatr Cardiol* 2011;4(2):103-10.
4. Zias EA, Mavroudis C, Cook KE, Makarewicz AJ, Backer CL, Hernandez JM. The effect of pulmonary circulation hemodynamics on right ventricular unloading via the bidirectional Glenn shunt: implications for congenitally corrected transposition repair. *Semin Thorac Cardiovasc Surg Pediatr Card Surg Annu* 2003;6:27-32.
5. Malhotra SP, Reddy VM, Qiu M, Pirolli TJ, Barboza L, Reinhartz O, Hanley FL. The hemi-Mustard/bidirectional Glenn atrial switch procedure in the double-switch operation for congenitally corrected transposition of the great arteries: rationale and midterm results. *J Thorac Cardiovasc Surg* 2011;141(1):162-70.
6. Talwar S, Bansal A, Choudhary SK, Kothari SS, Juneja R, Saxena A, Airan B. Results of Fontan operation in patients with congenitally corrected transposition of great arteries. *Interact Cardiovasc Thorac Surg* 2016;22(2):188-93.
7. Hahn RT, Abraham T, Adams MS, Bruce CJ, Glas KE, Lang RM, et al. Guidelines for performing a comprehensive transesophageal echocardiographic examination: recommendations from the American Society of Echocardiography and the Society of Cardiovascular Anesthesiologists. *J Am Soc Echocardiogr* 2013;26(9):921-64.
8. Devaney EJ, Charpie JR, Ohye RG, Bove EL. Combined arterial switch and Senning operation for congenitally corrected transposition of the great arteries: patient selection and intermediate results. *J Thorac Cardiovasc Surg* 2003;125(3):500-7.
9. Langley SM, Winlaw DS, Stumper O, Dhillon R, De Giovanni JV, Wright JG, et al. Midterm results after restoration of the morphologically left ventricle to the systemic circulation in patients with congenitally corrected transposition of the great arteries. *J Thorac Cardiovasc Surg* 2003;125(6):1229-41.
10. Van Praagh R, Van Praagh S. Anatomically corrected transposition of the great arteries. *Br Heart J* 1967;29(1):112-9.
11. Termignon JL, Leca F, Vouhe PR, Vernant F, Bical OM, Lecompte Y, Neveux JY. "Classic" repair of congenitally corrected transposition and ventricular septal defect. *Ann Thorac Surg* 1996;62(1):199-206.
12. Quinn DW, McGuirk SP, Metha C, Nightingale P, de Giovanni JV, Dhillon R, et al. The morphologic left ventricle that requires training by means of pulmonary artery banding before the double-switch procedure for congenitally corrected transposition of the great arteries is at risk of late dysfunction. *J Thorac Cardiovasc Surg* 2008;135(5):1137-44.
13. Scheurer MA, Hill EG, Vasuki N, Maurer S, Graham EM, Bandisode V, et al. Survival after bidirectional cavopulmonary anastomosis: analysis of preoperative risk factors. *J Thorac Cardiovasc Surg* 2007;134(1):82-9, 89.e1-2.
14. Zhang T, Shi Y, Wu K, Hua Z, Li S, Hu S, Zhang H. Uncontrolled antegrade pulmonary blood flow and delayed Fontan completion after the bidirectional Glenn procedure: real-world outcomes in China. *Ann Thorac Surg* 2016;101(4):1530-8.
15. Stamm C, Friehs I, Mayer JE Jr, Zurakowski D, Triedman JK, Moran AM, et al. Long-term results of the lateral tunnel Fontan operation. *J Thorac Cardiovasc Surg* 2001;121(1):28-41.
16. d'Udekem Y, Cheung MM, Setyapranata S, Iyengar AJ, Kelly P, Buckland N, et al. How good is a good Fontan? Quality of life and exercise capacity of Fontans without arrhythmias. *Ann Thorac Surg* 2009;88(6):1961-9.
17. Horer J, Schreiber C, Krane S, Prodan Z, Cleuziou J, Vogt M, et al. Outcome after surgical repair/palliation of congenitally corrected transposition of the great arteries. *Thorac Cardiovasc Surg* 2008;56(7):391-7.
18. Hsu KH, Chang CI, Huang SC, Chen YS, Chiu IS. 17-year experience in surgical management of congenitally corrected transposition of the great arteries: a single-centre's experience. *Eur J Cardiothorac Surg* 2016;49(2):522-7.
19. Reddy VM, McElhinney DB, Silverman NH, Marianeschi SM, Hanley FL. Partial biventricular repair for complex congenital heart defects: an intermediate option for complicated anatomy or functionally borderline right complex heart. *J Thorac Cardiovasc Surg* 1998;116(1):21-7.
20. Sojak V, Kuipers I, Koolbergen D, Rijlaarsdam M, Hruda J, Blom N, Hazekamp M. Mid-term results of bidirectional cavopulmonary anastomosis and hemi-Mustard procedure in anatomic correction of congenitally corrected transposition of the great arteries. *Eur J Cardiothorac Surg* 2012;42(4):680-4.
21. Iyengar AJ, Winlaw DS, Galati JC, Celermajer DS, Wheaton GR, Gentles TL, et al. Trends in Fontan surgery and risk factors for early adverse outcomes after Fontan surgery: the Australia and New Zealand Fontan Registry experience. *J Thorac Cardiovasc Surg* 2014;148(2):566-75.
22. Honjo O, Mertens L, Van Arsdell GS. Atrioventricular valve repair in patients with single-ventricle physiology: mechanisms, techniques of repair, and clinical outcomes. *Semin Thorac Cardiovasc Surg Pediatr Card Surg Annu* 2011;14(1): 75-84.

23. Ly M, Belli E, Leobon B, Kortas C, Grollmuss OE, Piot D, et al. Results of the double switch operation for congenitally corrected transposition of the great arteries. *Eur J Cardiothorac Surg* 2009;35(5):879-84.
24. Karl TR, Weintraub RG, Brizard CP, Cochrane AD, Mee RB. Senning plus arterial switch operation for discordant (congenitally corrected) transposition. *Ann Thorac Surg* 1997; 64(2):495-502.
25. Murtuza B, Barron DJ, Stumper O, Stickley J, Eaton D, Jones TJ, Brawn WJ. Anatomic repair for congenitally corrected transposition of the great arteries: a single-institution 19-year experience. *J Thorac Cardiovasc Surg* 2011;142(6):1348-57. e1.
26. Duncan BW, Mee RB, Mesia CI, Qureshi A, Rosenthal GL, Seshadri SG, et al. Results of the double switch operation for congenitally corrected transposition of the great arteries. *Eur J Cardiothorac Surg* 2003;24(1):11-20.
27. Da Silva JP, Da Silva LF, Baumgratz JF, Castro RM, Bezerra RF, Guillhen JC. Root translocation in congenitally corrected transposition of the great arteries with ventricular septal defect and pulmonary stenosis, and other lesions. *Semin Thorac Cardiovasc Surg Pediatr Card Surg Annu* 2015;18(1):34-9.
28. DiBardino DJ, Heinle JS, Fraser CD Jr. The hemi-Mustard, bi-directional Glenn, and Rastelli operations used for correction of congenitally corrected transposition, achieving a "ventricle and a half" repair. *Cardiol Young* 2004;14(3):330-2.
29. Ikai A, Koizumi J, Kin H, Mukaida M, Takahashi S, Oyama K, Okabayashi H. Aortic translocation using the hemi-Mustard procedure for corrected transposition. *Ann Thorac Surg* 2012;94(3):996-8.